









Subcutaneous Fat Necrosis of the Newborn

Pearls

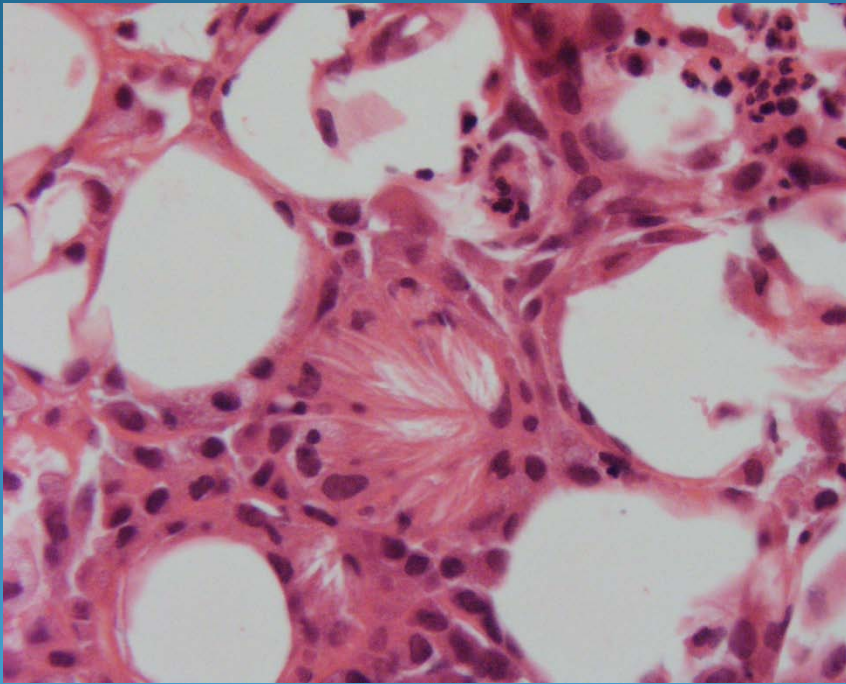

- Spindle-shaped clefts in adipocytes
- Giant cells
- May have neutrophils and necrosis