











Steatocystoma

Pearls

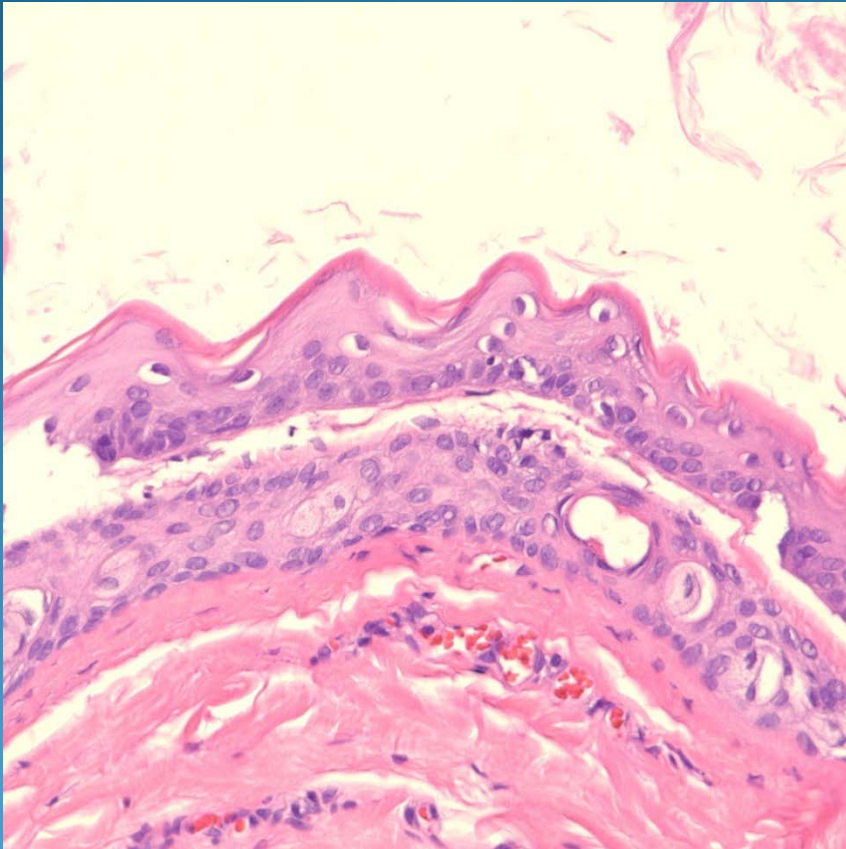

- Epidermal cyst with embedded sebaceous glands in the wall
- Corrugated hyperkeratotic inner lining
- Multiplex and simplex cases histologically identical