











Sebaceous Adenoma

Pearls



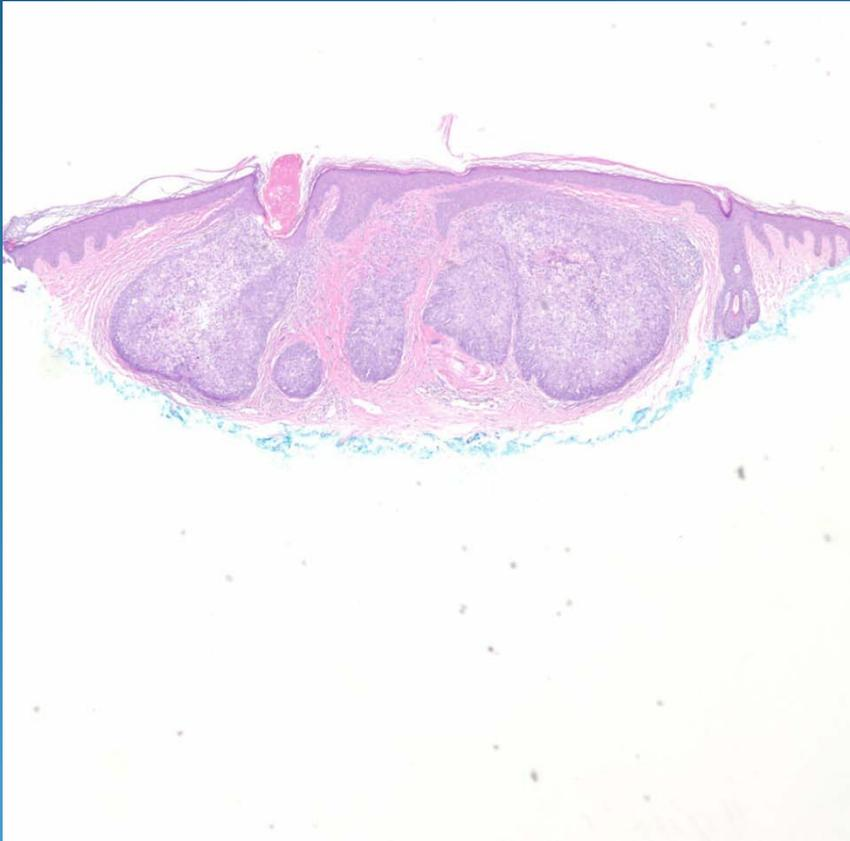

- Circumscribed proliferation of basaloid cells with epidermal attachment
- Lacks peripheral palisading or stromal-tumor clefting
- Mature sebocytes comprise majority of epithelial cells