











Porphyria Cutanea Tarda

Pearls

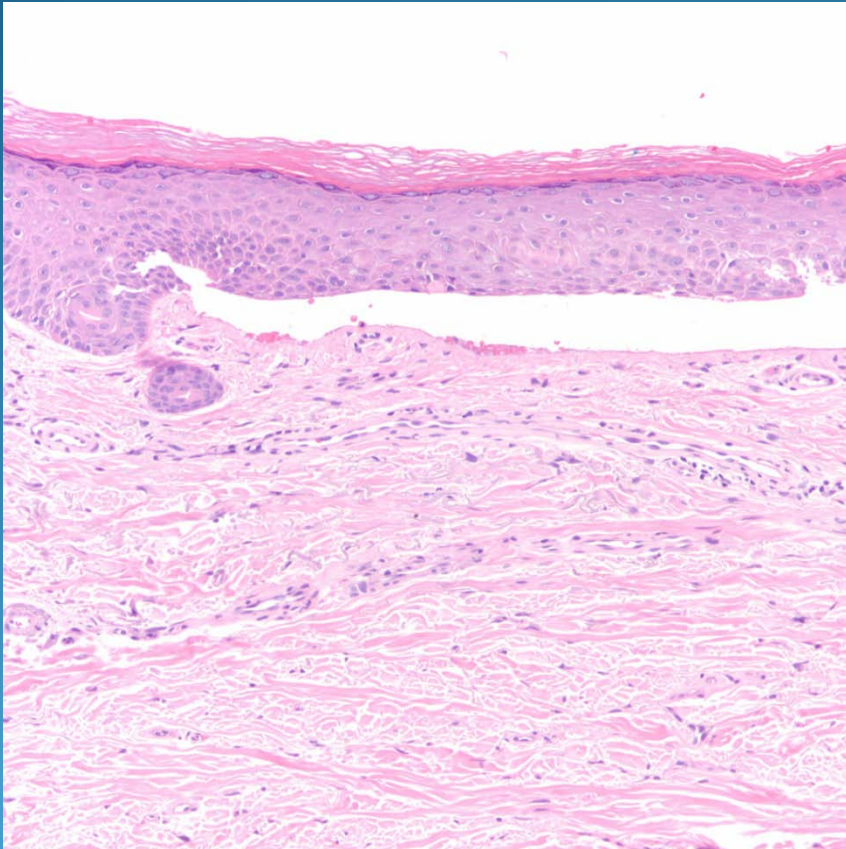

- Inflammatory cell poor subepidermal blister on sun damaged skin
- Festooning of dermal papillae
- Hyalinization around superficial vessels
- DIF: Negative
- DDX: EBA, BP, bullous LE