









# Porokeratosis of Mibelli

# Pearls



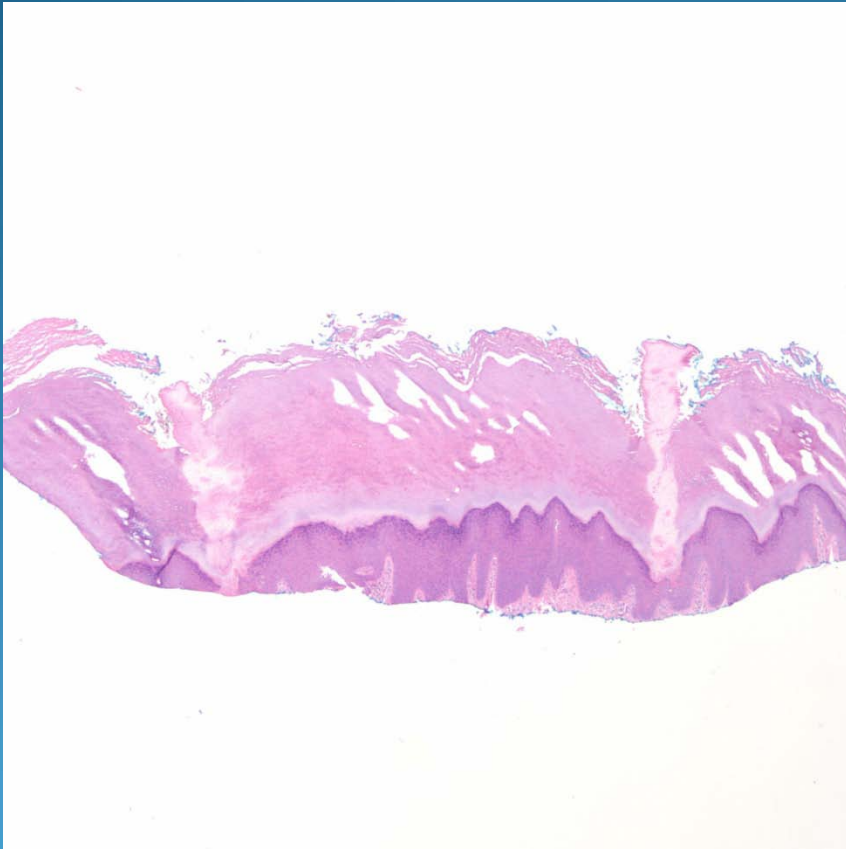

- Hyperplastic epidermis with the outline of a verruca vulgaris or seborrheic keratosis
- Look for cornoid lamella