

Penile Intraepithelial Neoplasia (PIN)-Differentiated

Notes

- This REALLY is the glans penis. It is an amazing biopsy because of all the solar elastosis.
- The patient is a nudist with multiple skin cancers!
- The old term for this lesion is erythroplasia of Queyrat or Bowen's disease

Partial to
Full
Thickness
Atypical
Keratino-
cytes

Irregular squamous hyperplasia



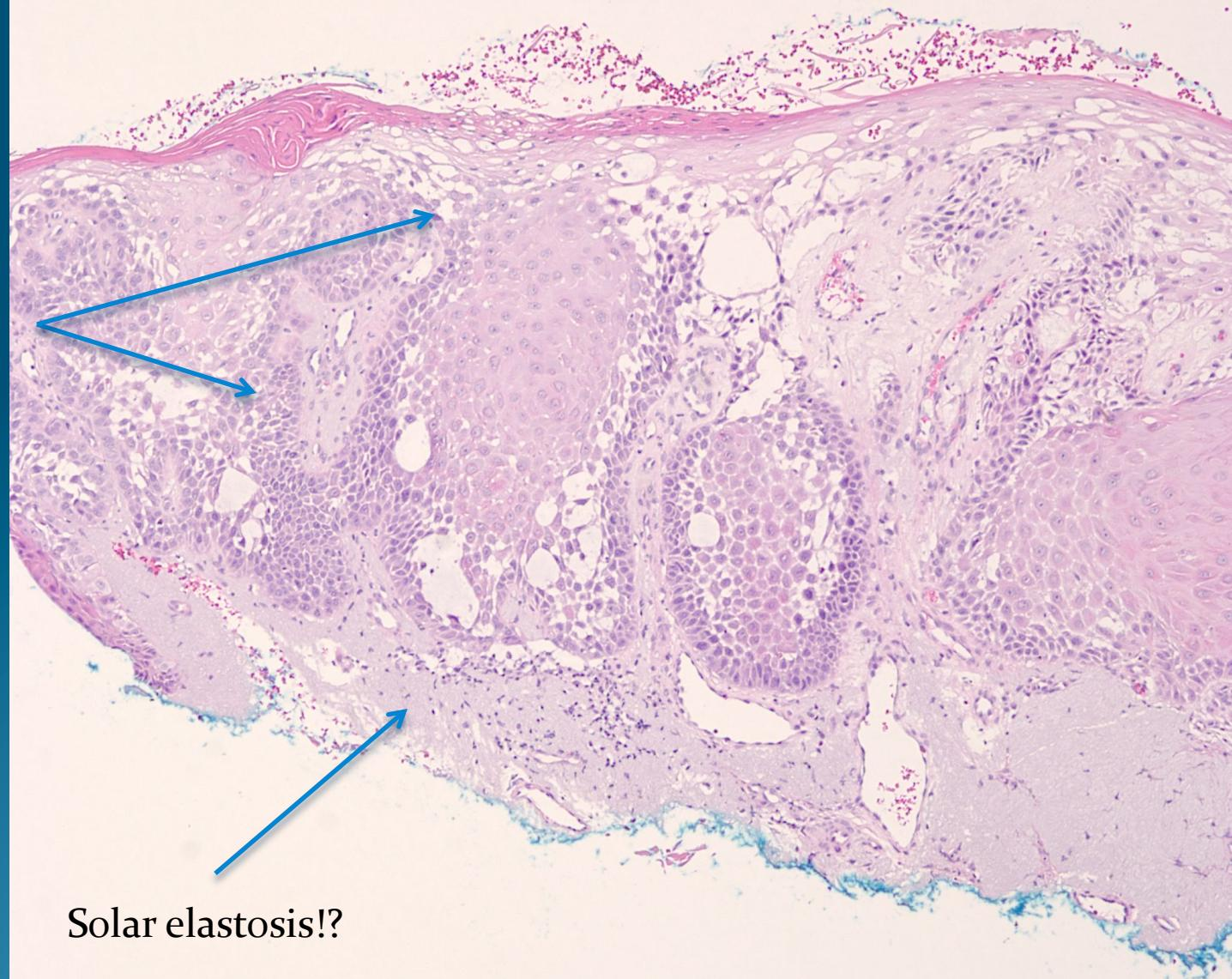

Solar elastosis!?