









What is the best diagnosis?

- Neurofibroma
- Traumatic neuroma
- Palisaded and encapsulate neuroma
- Schwannoma
- Hypopigmented blue nevus

Palisaded and Encapsulated Neuroma

Circumscribed dermal tumor



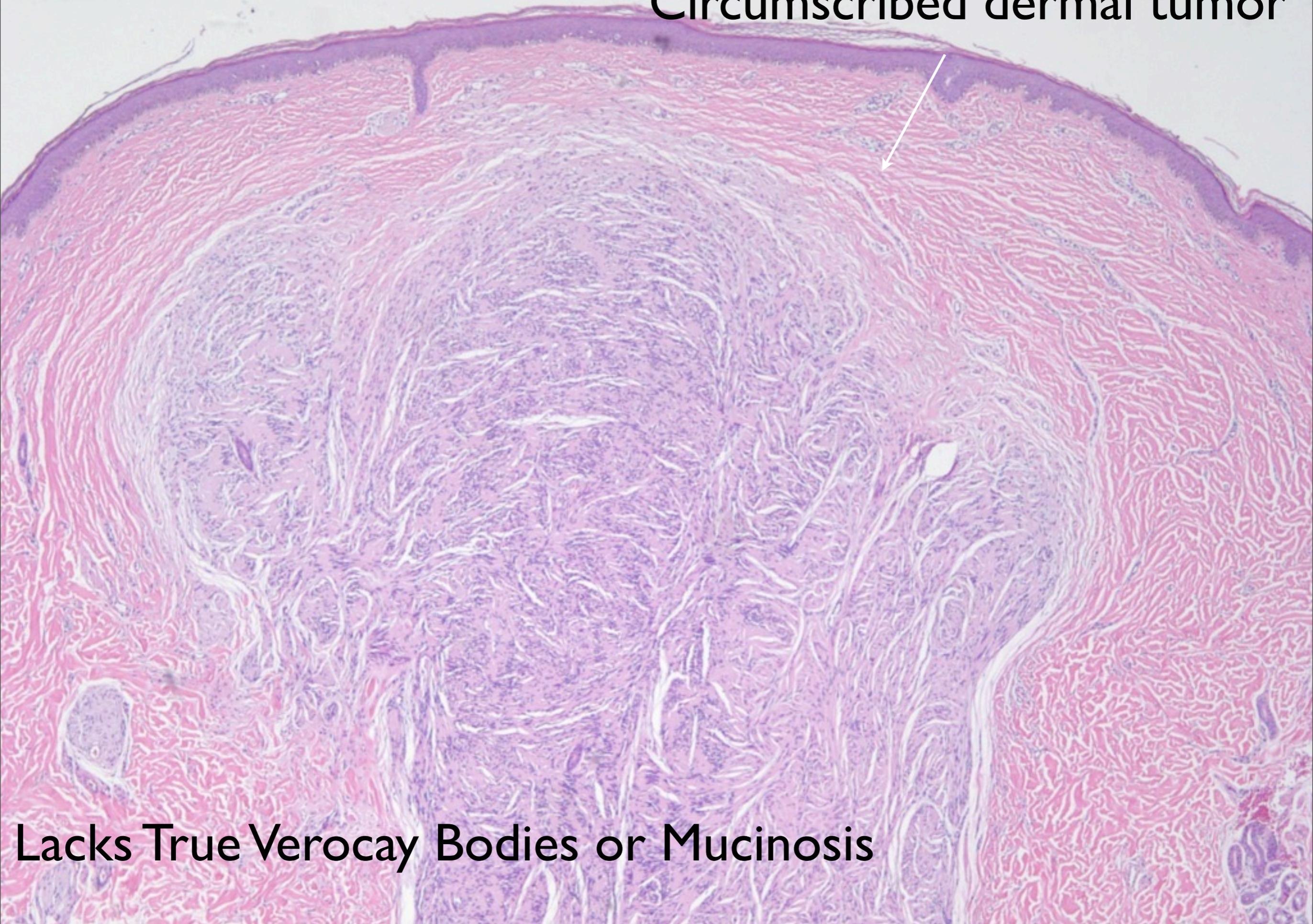

Lacks True Verocay Bodies or Mucinosis