Lymphomatoid Papulosis



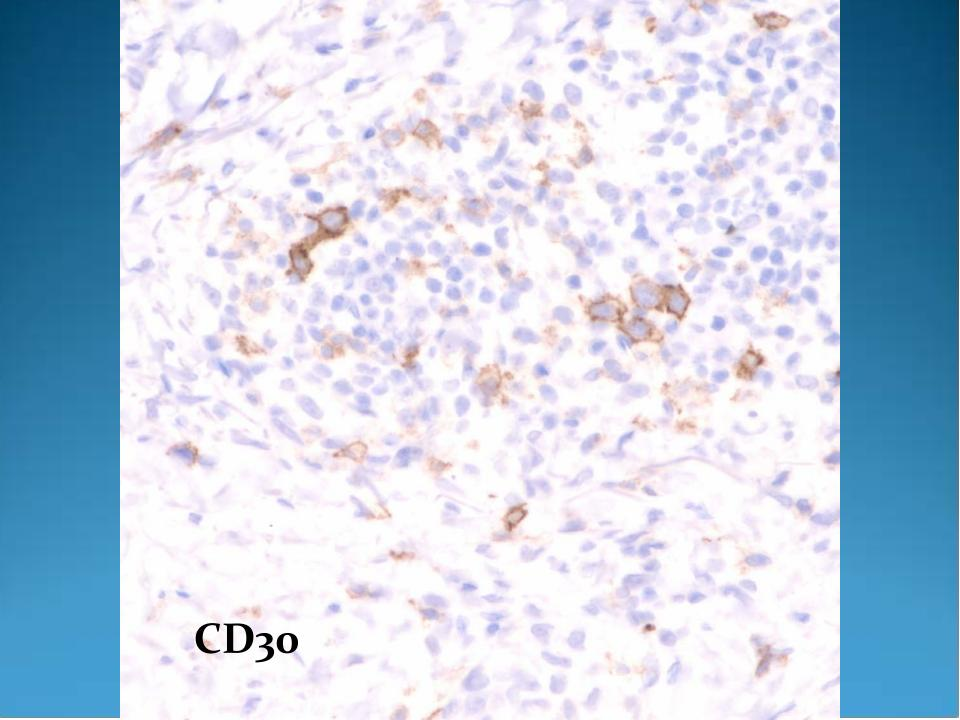

Pearls



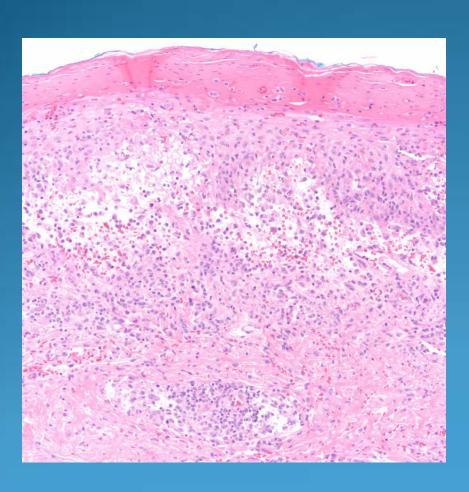

- Mixed inflammatory cell infiltrate, often lichenoid
- High power look for atypical cells with cerebriform or Hodgkinlike changes
- Confirm with CD30
- DDX: Anaplastic Large cell lymphoma CD30+ will have infiltrate consisting predominately of atypical cells