Giemsa Stain



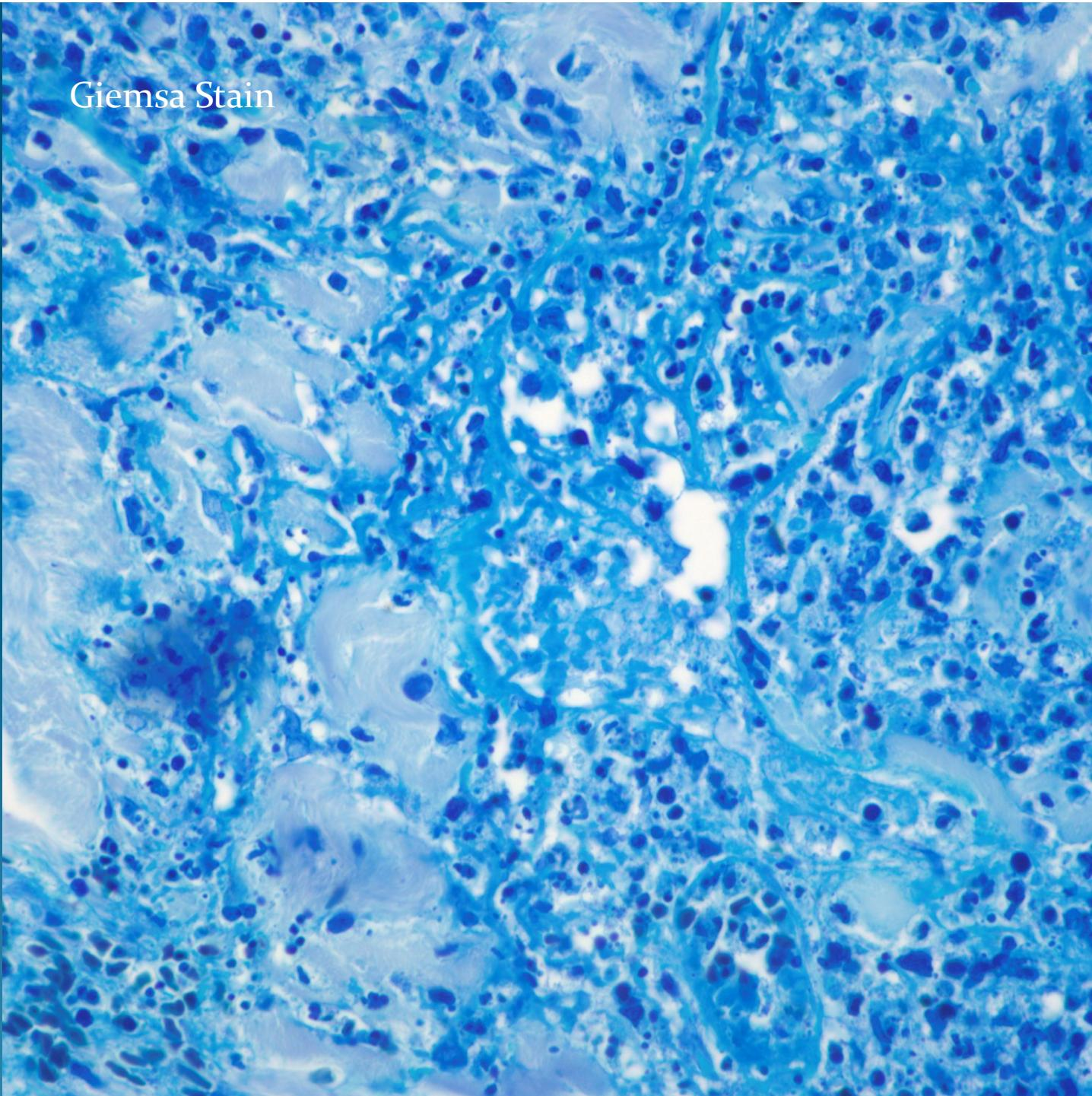

# What is the best diagnosis?

- A. Amebiasis
- B. Mucormycosis
- C. Aspergillosis
- D. Leishmaniasis
- E. Verruga peruana

# Leishmaniasis

Histiocytes  
with  
numerous  
Amasti-  
gotes

Suppura-  
tive  
necrosis

