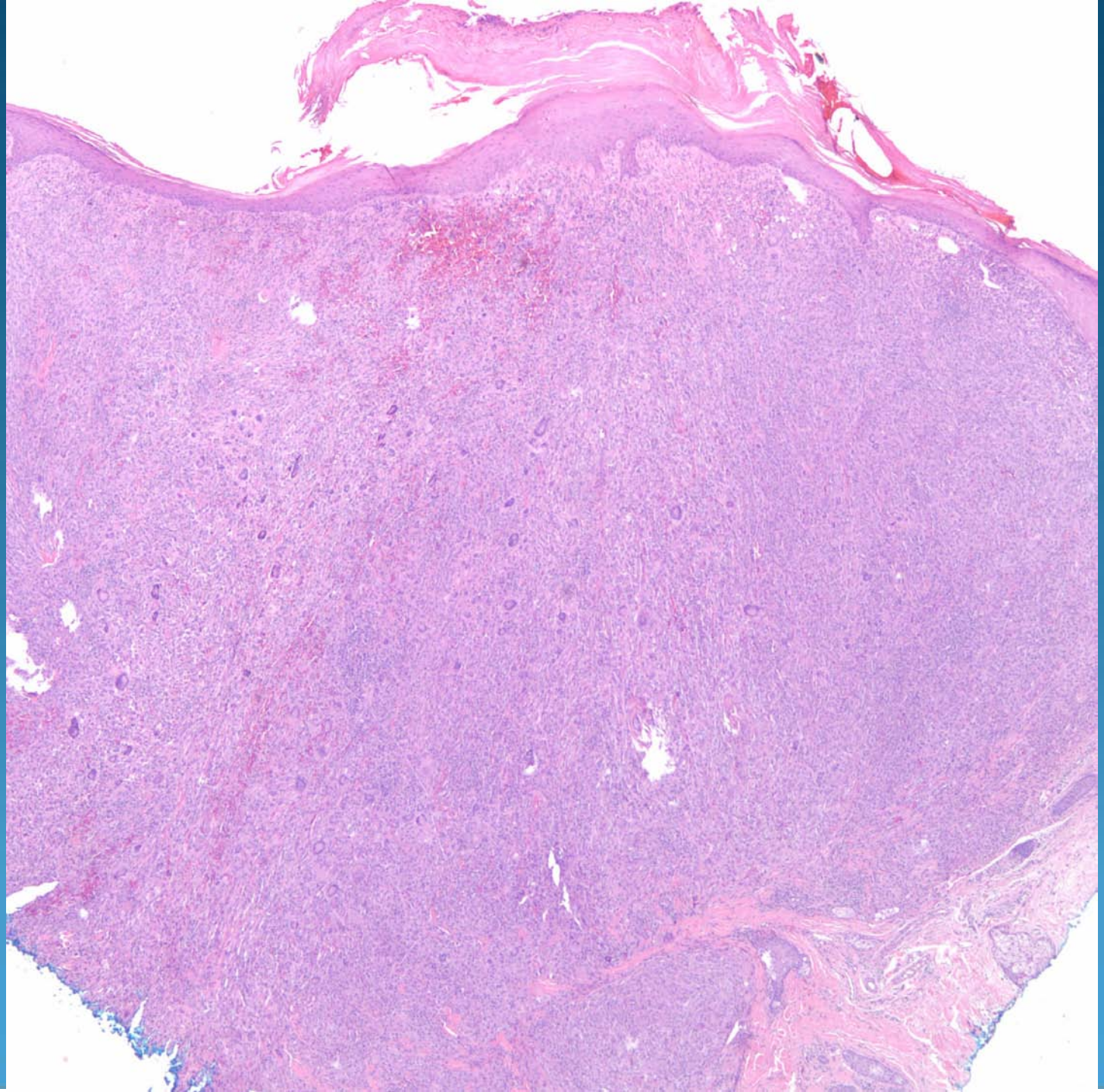

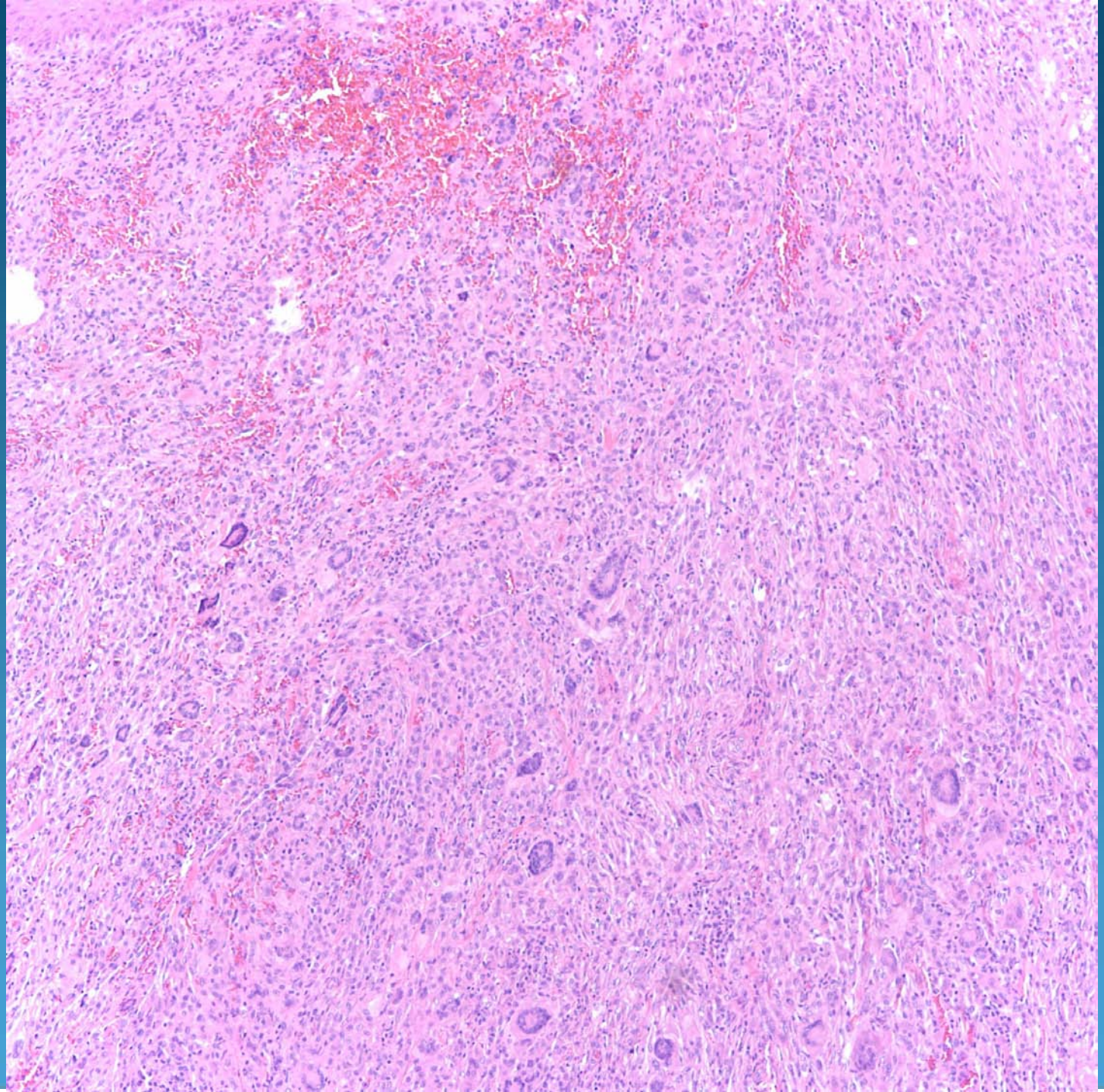

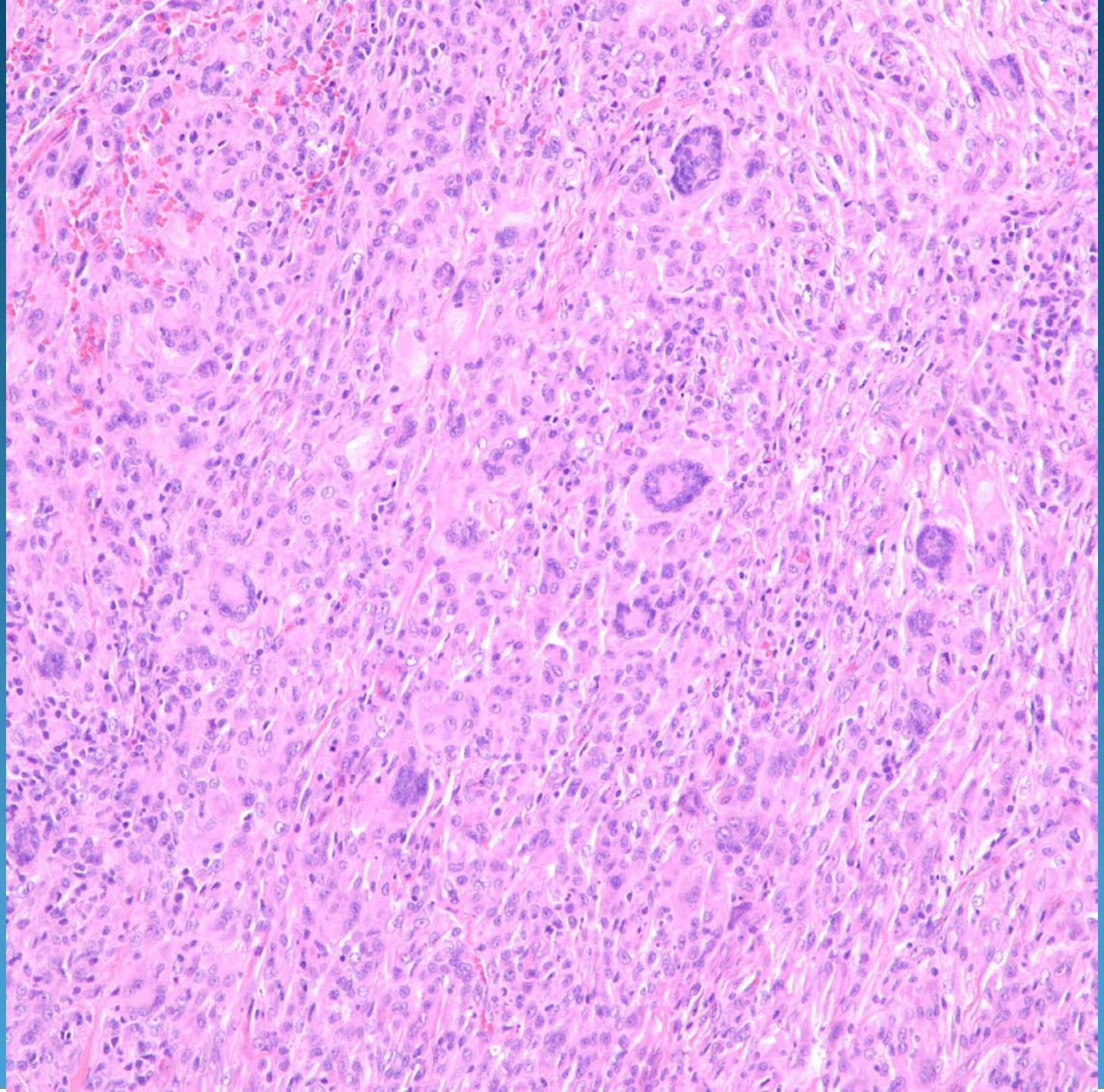

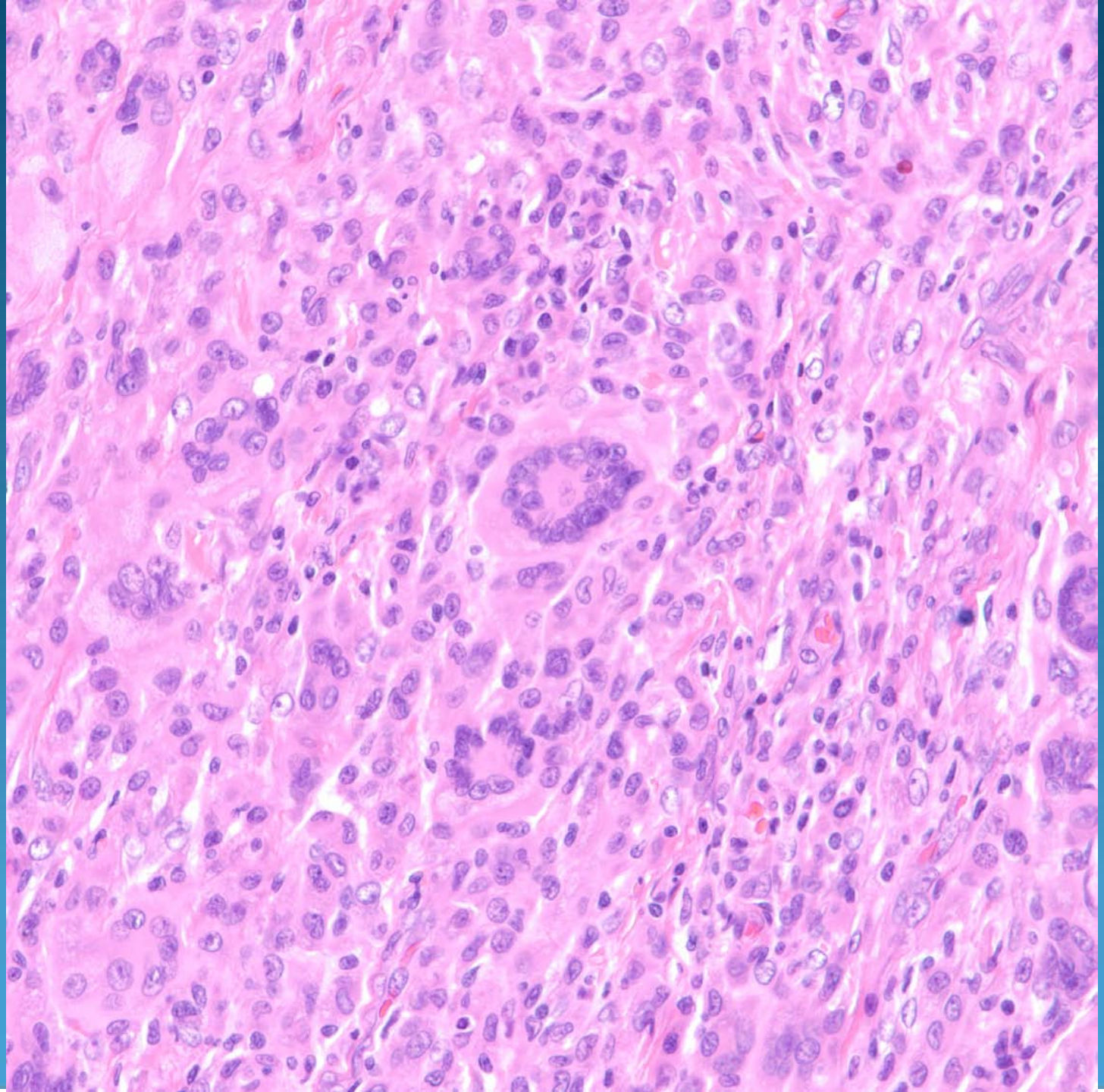

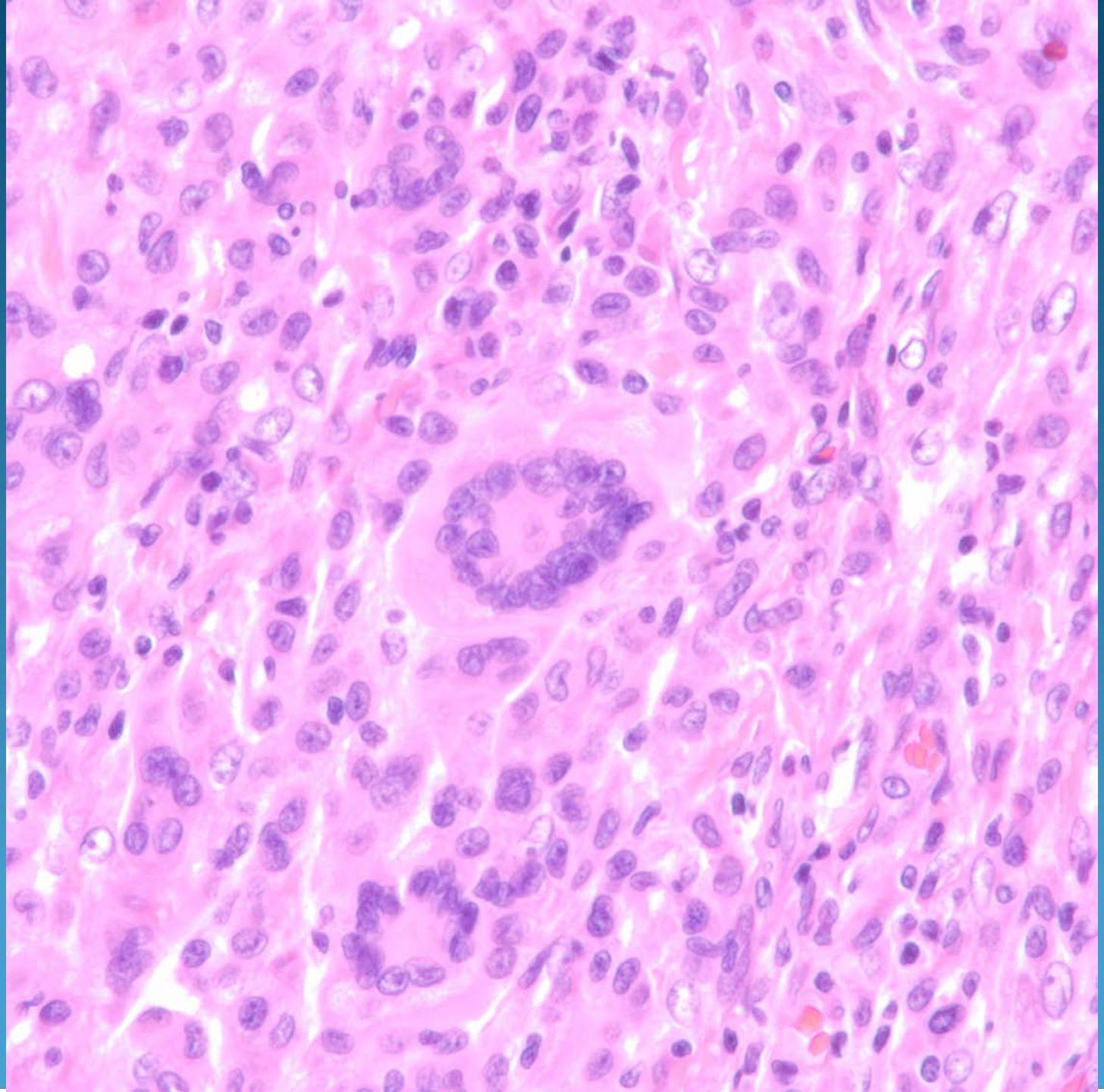

Juvenile Xanthogranuloma

Pearls

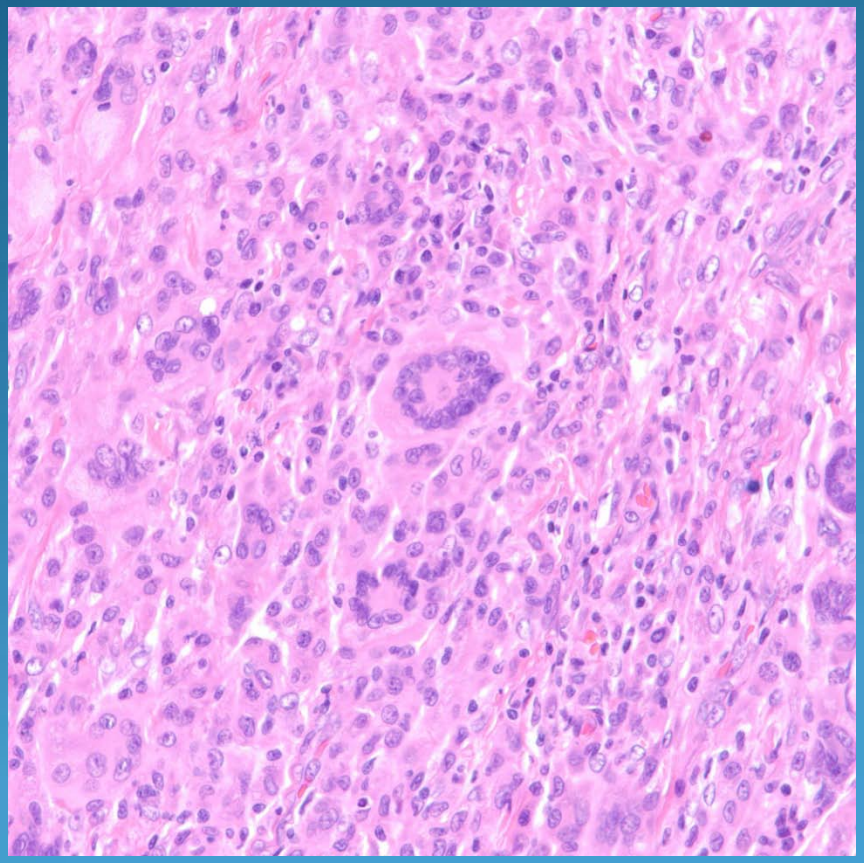

- Cellular mixed infiltrate which may be separated from epidermis by Grenz zone
- Touton-type giant cells
- Foamy histiocytes and chronic inflammatory cells