What is the best diagnosis?

- A. Focal cutaneous mucinosis
- B. Cutaneous myxoma
- C. Cellulitis
- D. Scleromyxedema
- E. Myxoid liposarcoma

Colloidal iron



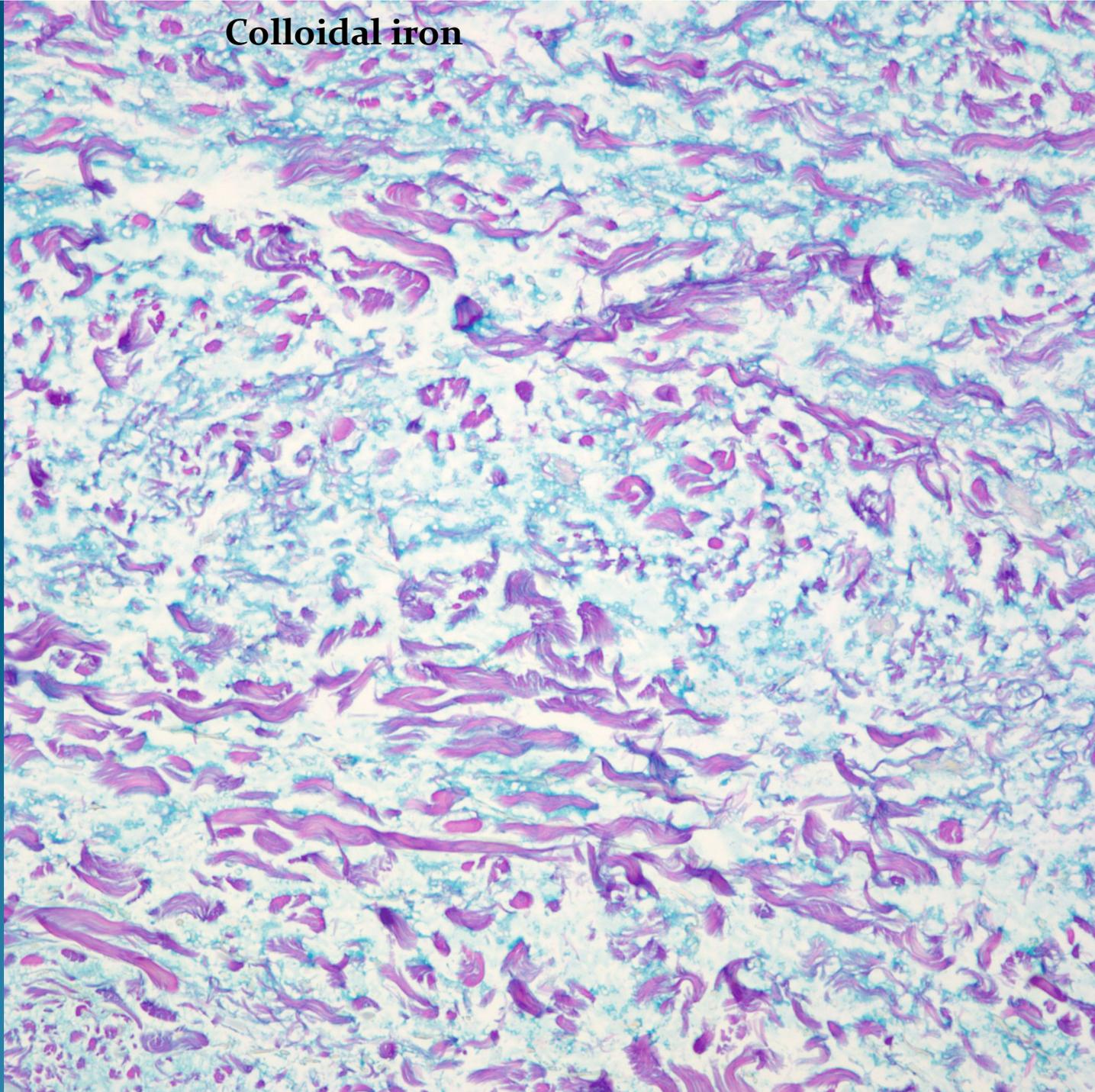

Pearls



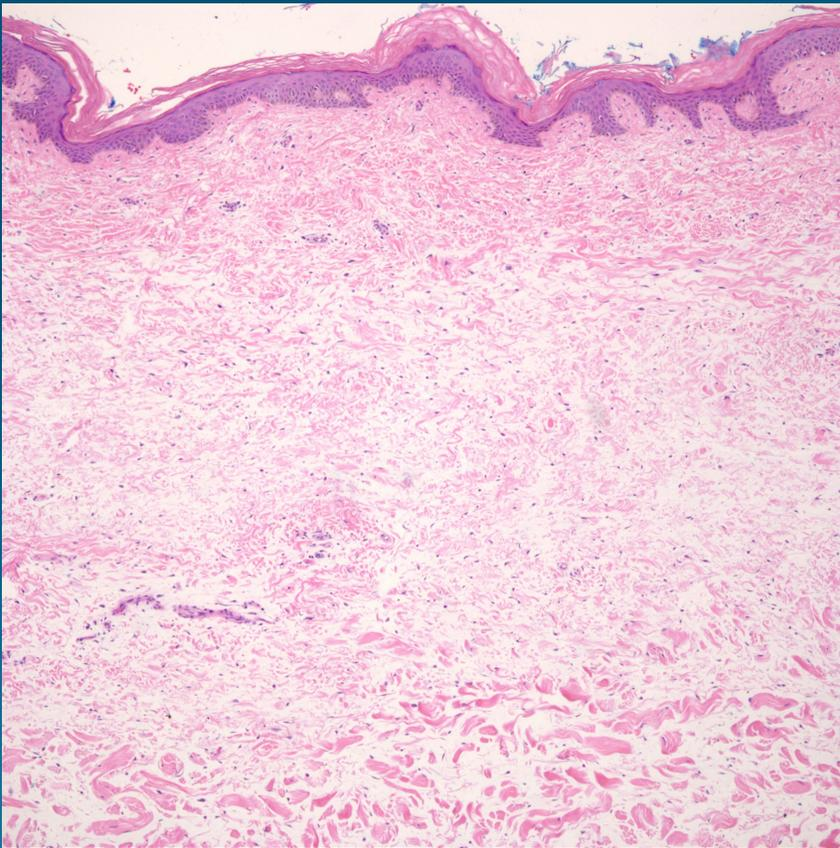

- Poorly circumscribed collection of paucicellular mucin in dermis
- No increase in fibroblasts, vascularity, or inflammatory cells
- Confirm with stains for mucin (colloidal iron, mucicarmine)