

# What is the best diagnosis?

- A. Lichen planus
- B. Lichen nitidus
- C. Erythema multiforme
- D. Gyrate erythema
- E. Granuloma annulare

# Erythema multiforme

Acute interface dermatitis

Variable epidermal necrosis



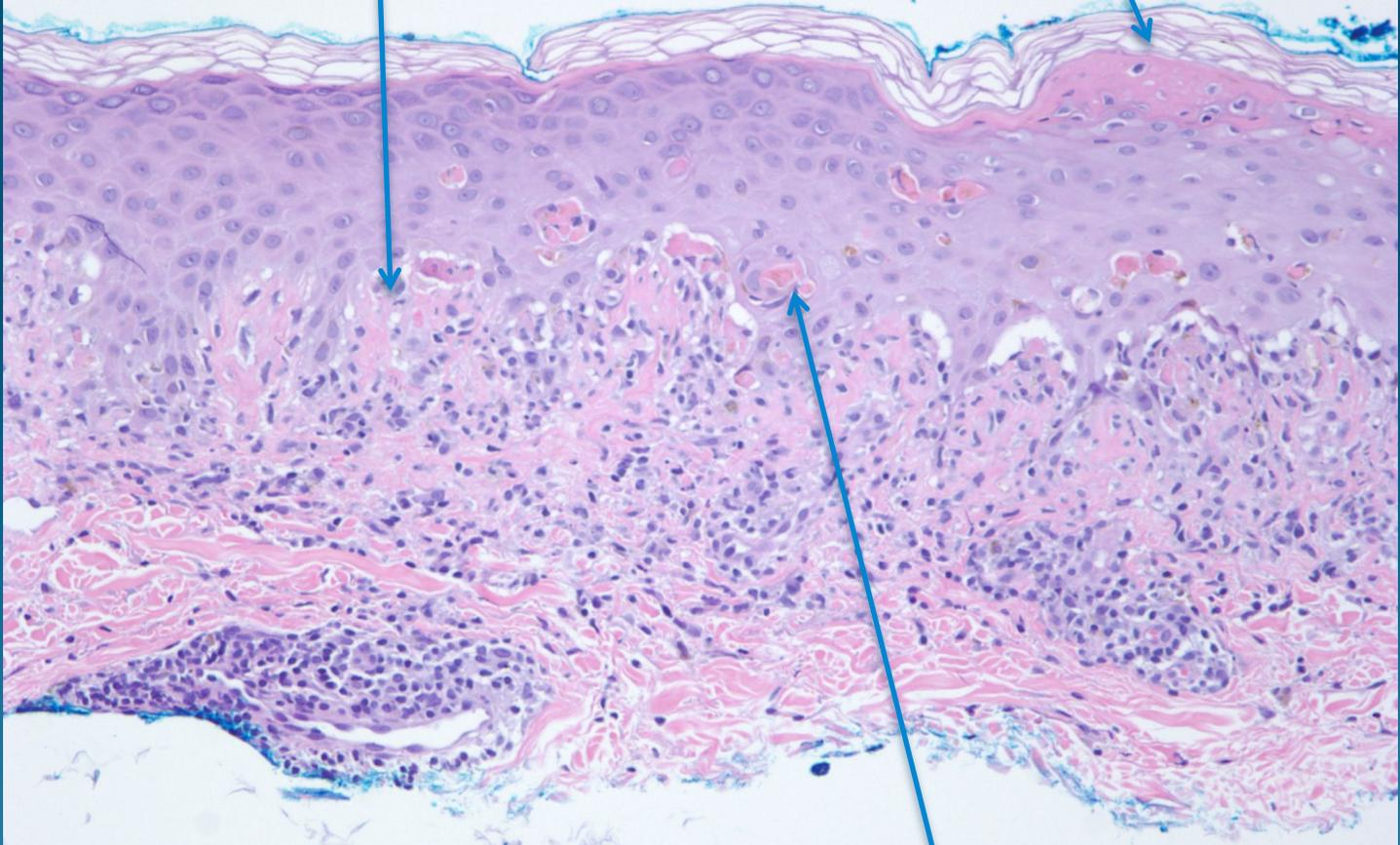

Cell poor lichenoid infiltrate

Dyskeratosis