# What is the best diagnosis?

- A. Cystic basal cell carcinoma
- B. Neurofibroma
- C. Myxofibrosarcoma
- D. Myxoid liposarcoma
- E. Digital Mucous Cyst

# Digital Mucous Cyst (Ganglion Cyst)

# Pearls



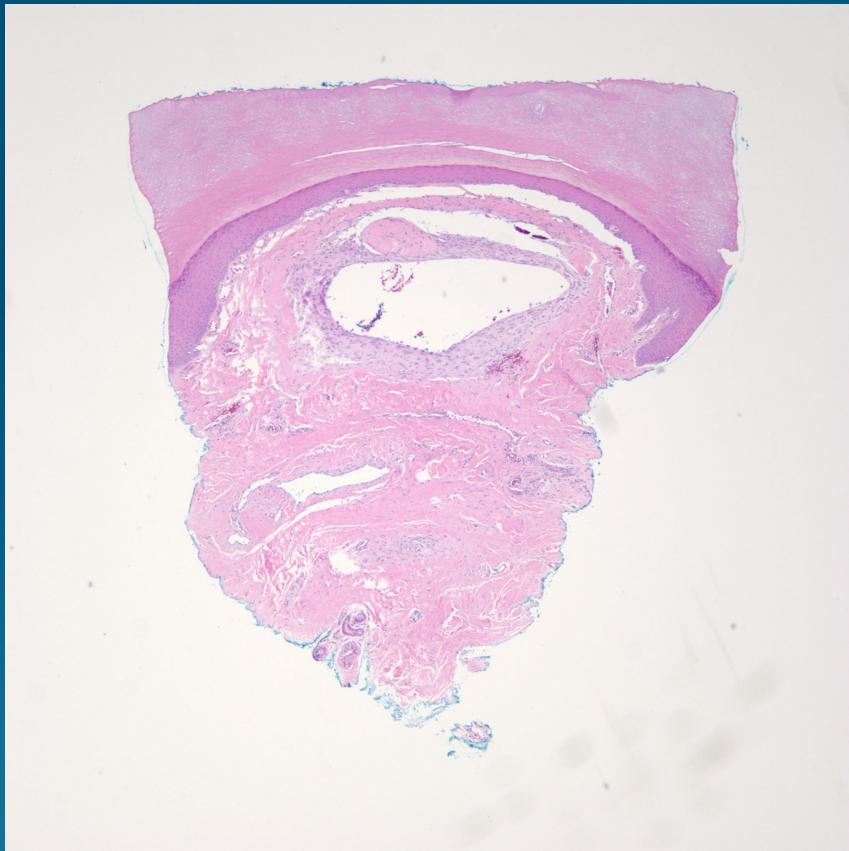

- Note acral location of biopsy
- Pseudocyst in superficial dermis surrounding acellular mucin
- Mucin extravasation in dermis with muciphages