# Dermatophytosis

## “The Sandwich Sign”



# PAS stain



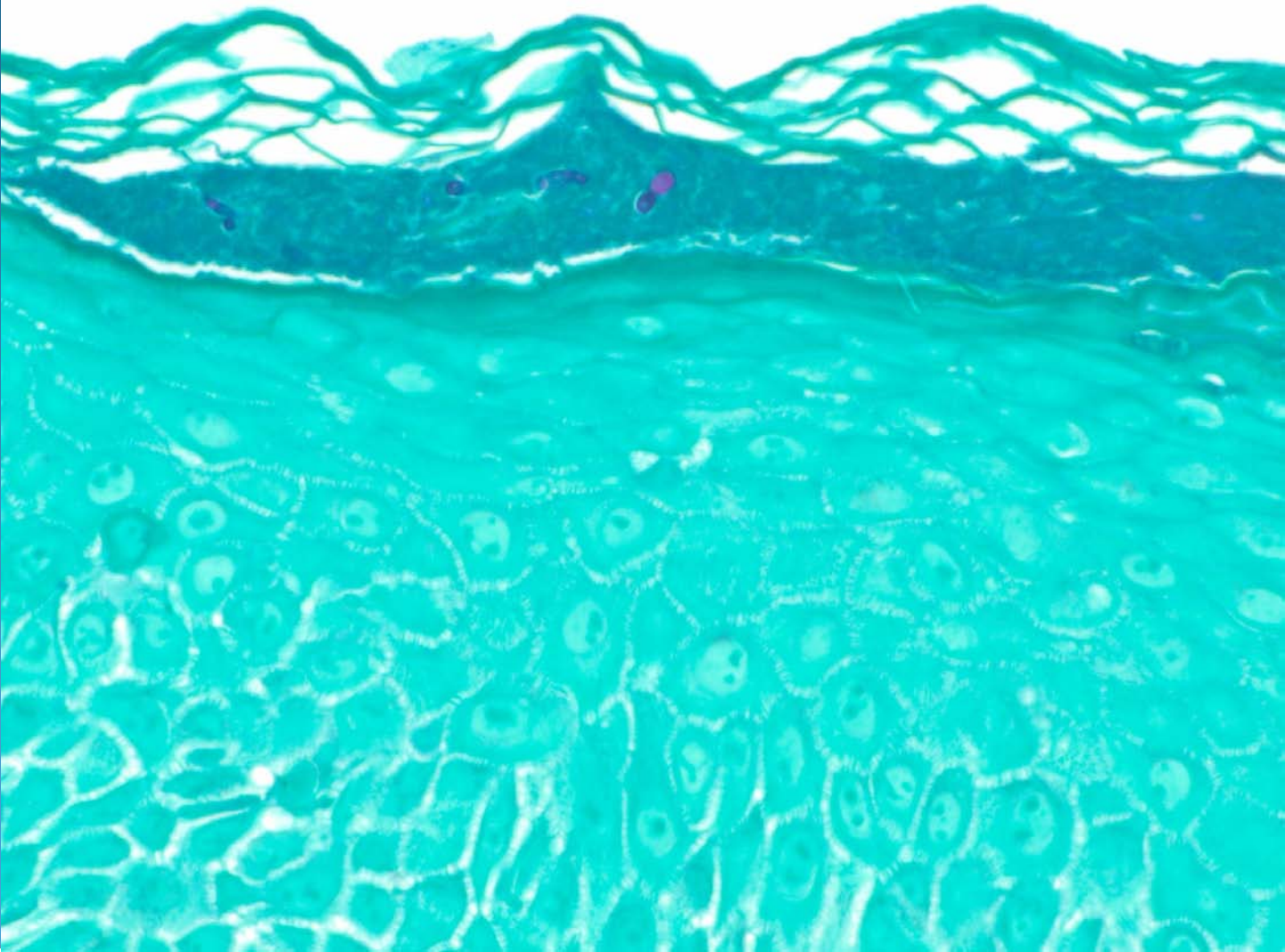

# Pearls



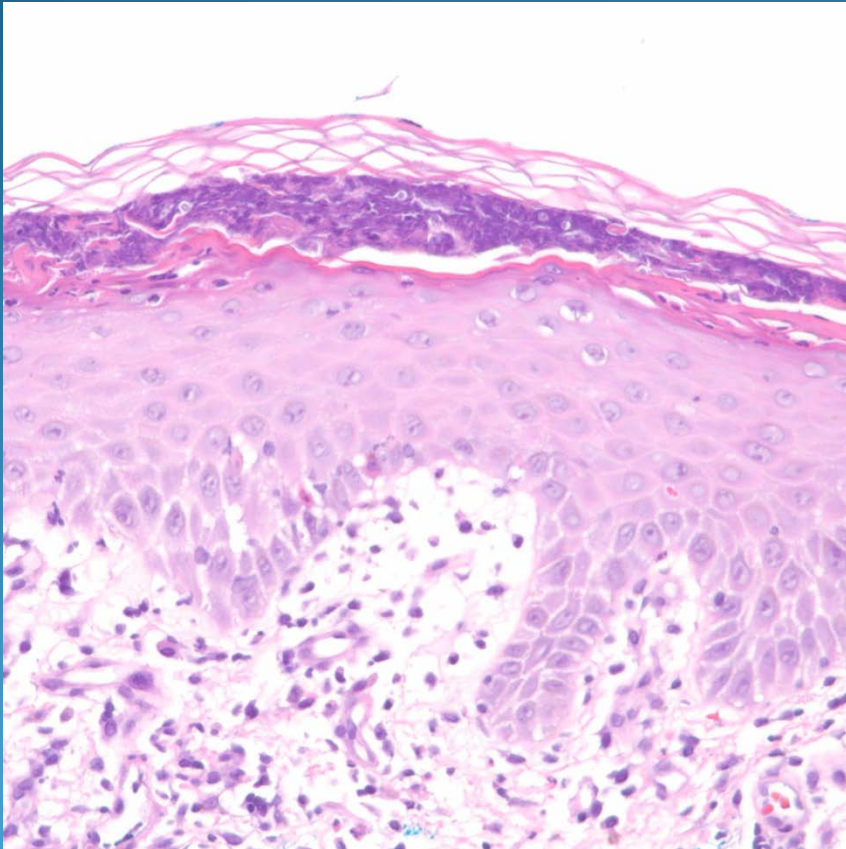

- Sandwich of layers of stratum corneum with basophilic debris “sandwiched” between
- Confirm with GMS or PAS for fungus