















Dermatofibroma with basaloid  
follicular induction (Hyperplasia)



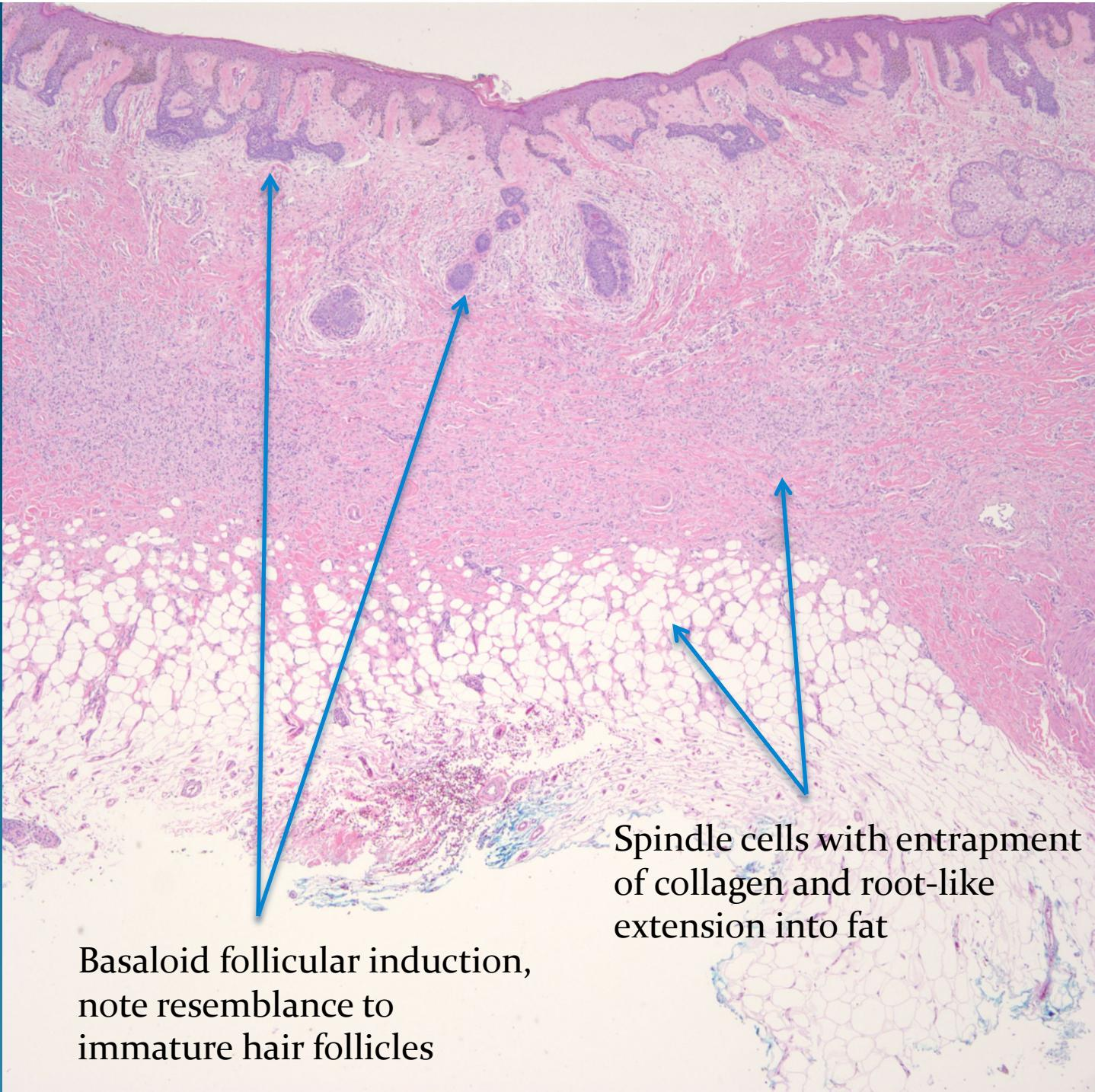

Basaloid follicular induction,  
note resemblance to  
immature hair follicles

Spindle cells with entrapment  
of collagen and root-like  
extension into fat