Colloid Millium

Pearls



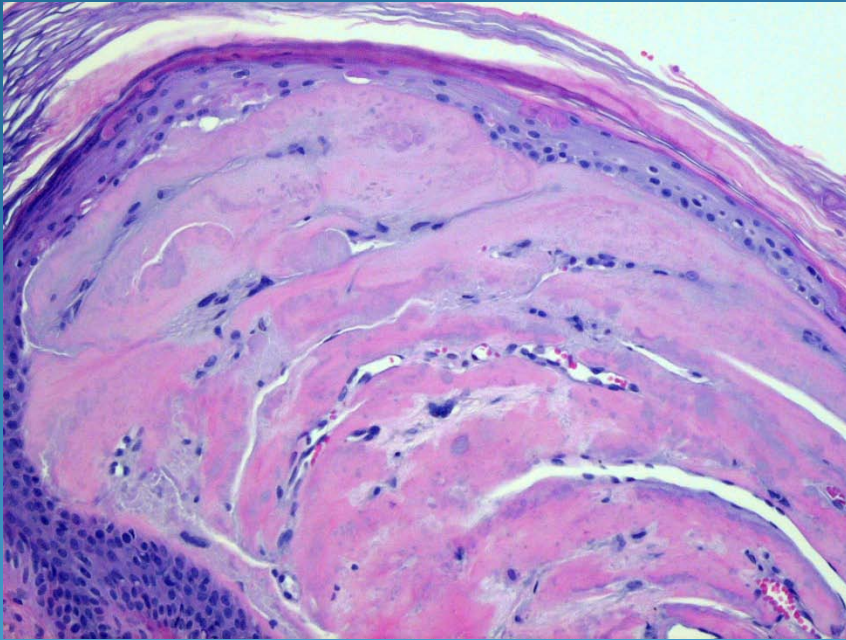

- Nodules of pink hyalinized material with clefts, preeminently in papillary dermis and extending into mid-dermis