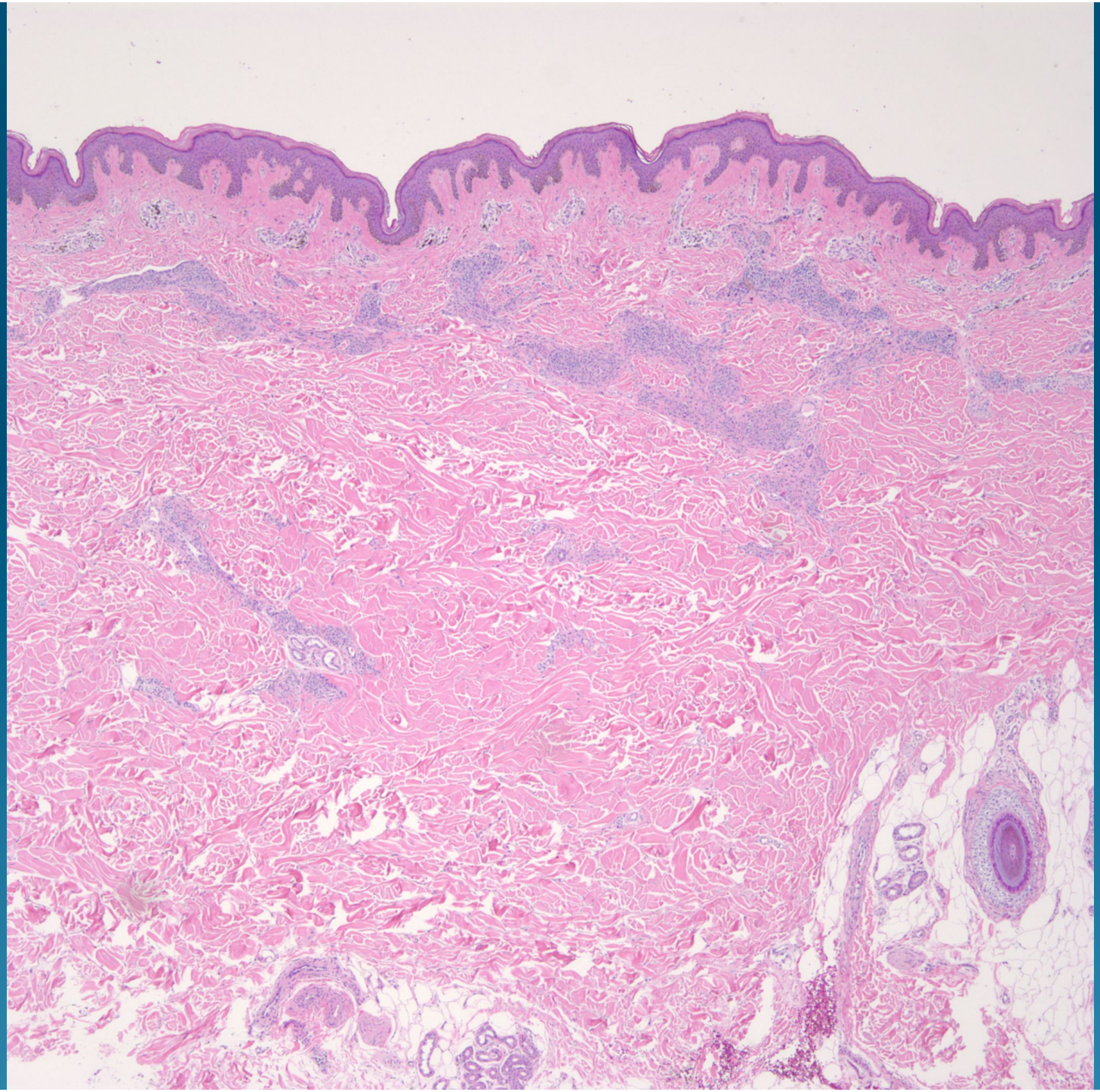

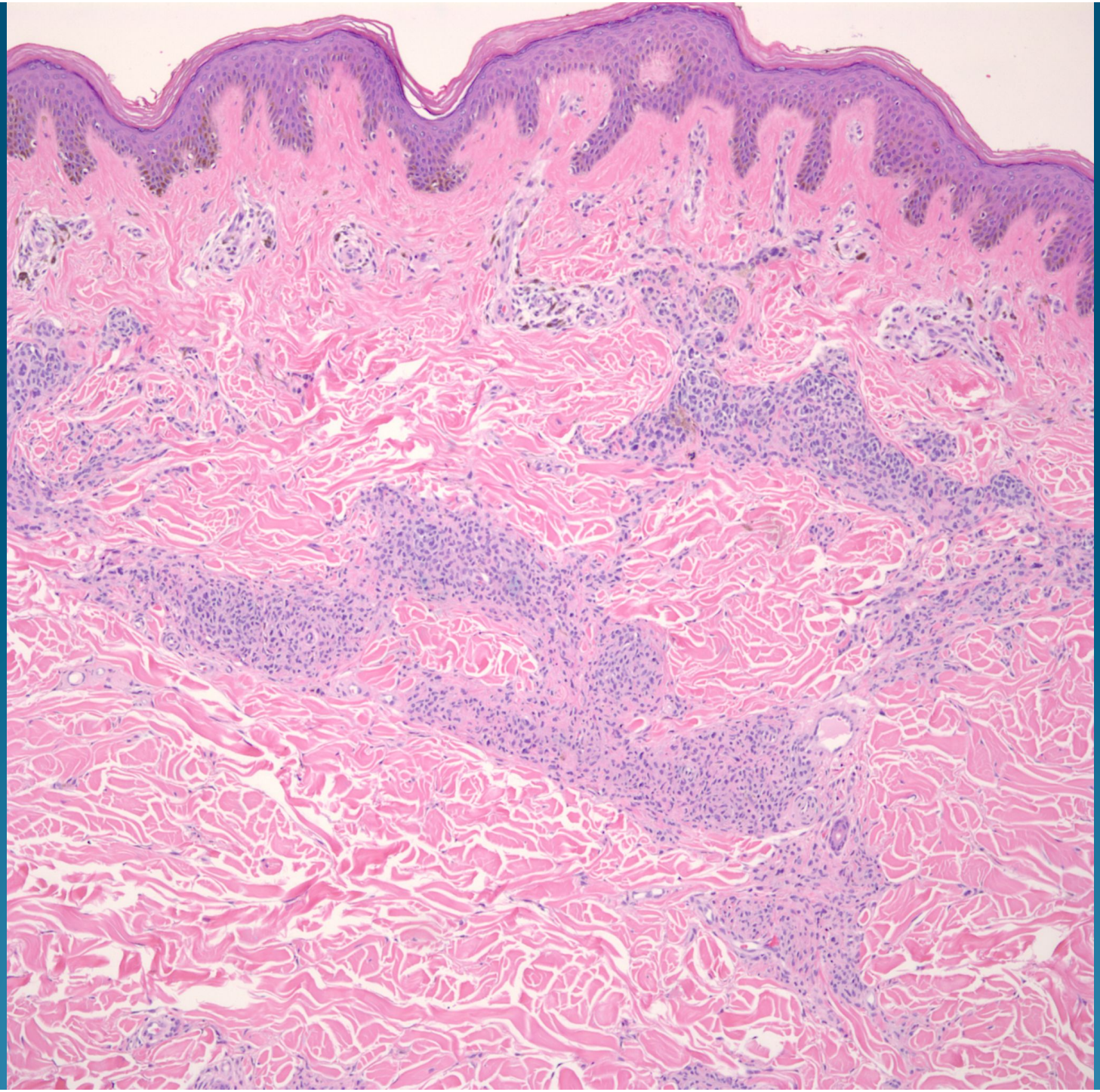

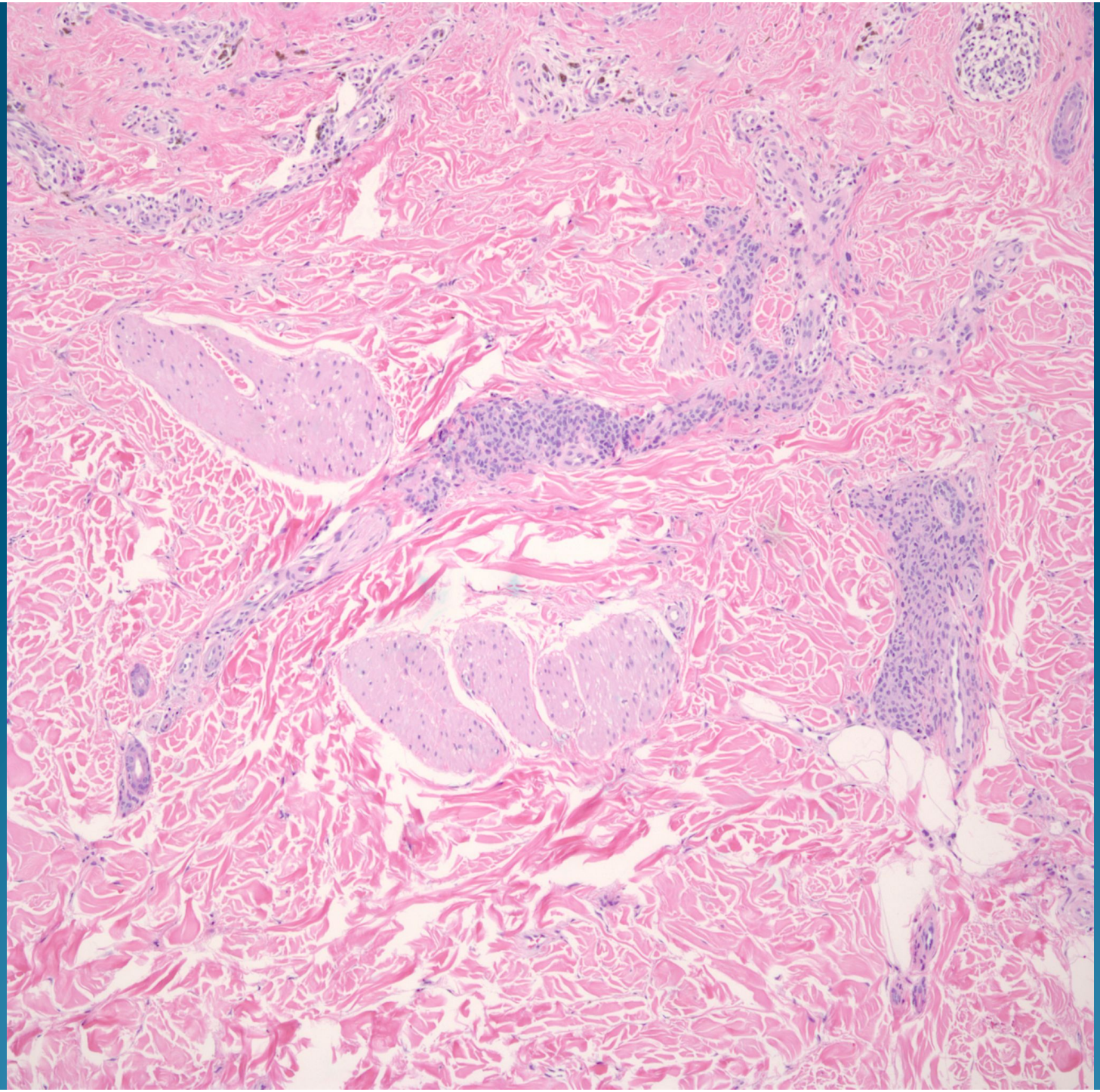

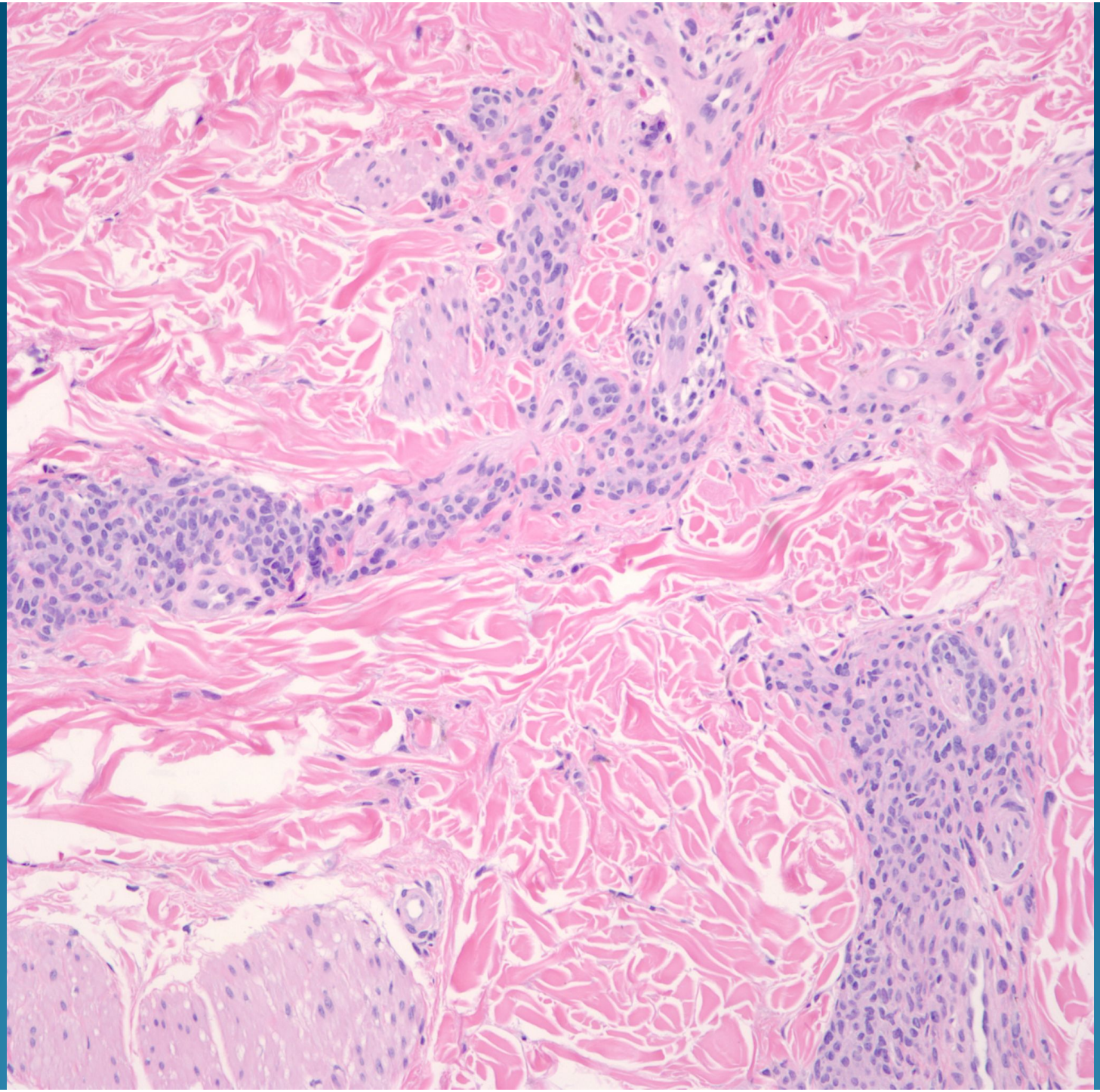

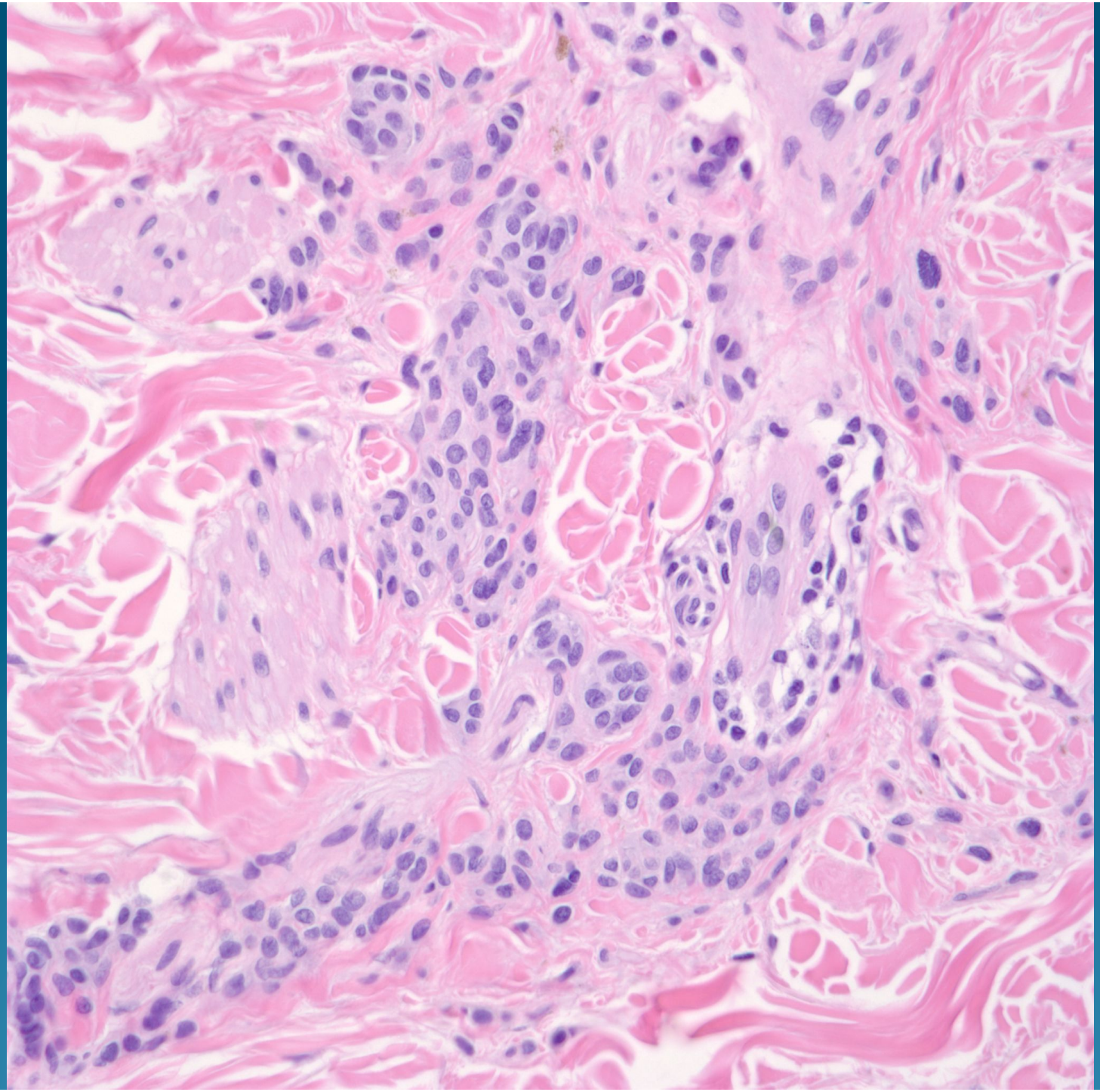

What is the best diagnosis?

A. Blue nevus
B. Erythema chronicum migrans
C. Spitz nevus
D. Granuloma annulare
E. Congenital nevus

Congenital Nevus

Pearls

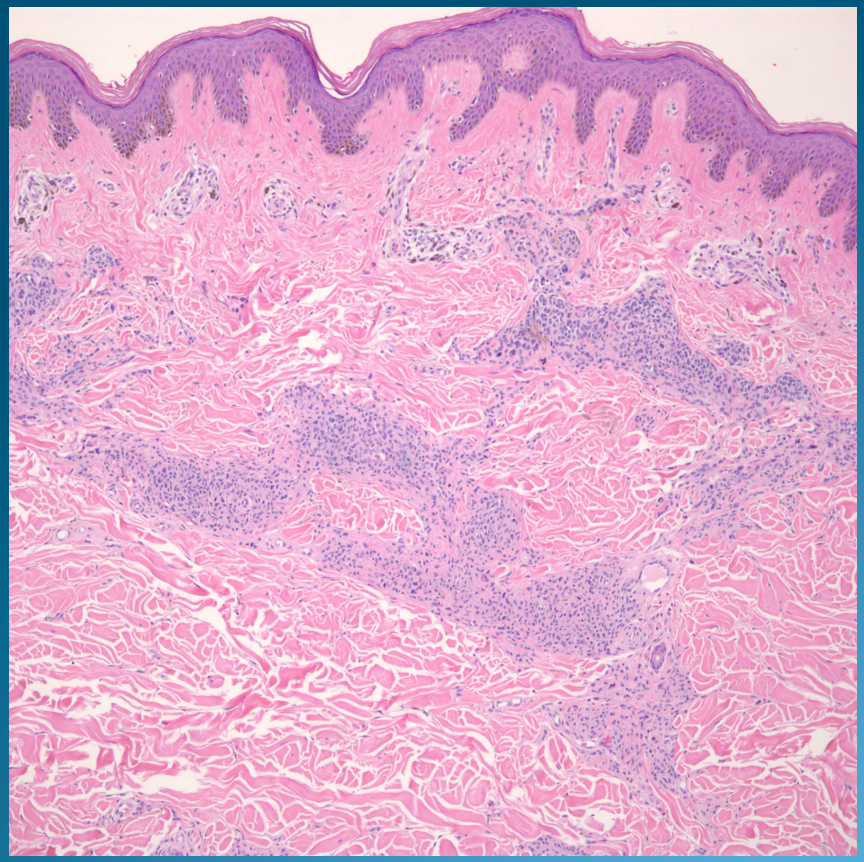

- Asymmetric proliferation of bland melanocytes
- Infiltration into pilosebaceous cases and eccrine ducts
- Variable melanin pigmentation