# Clear Cell Acanthoma

# Pearls



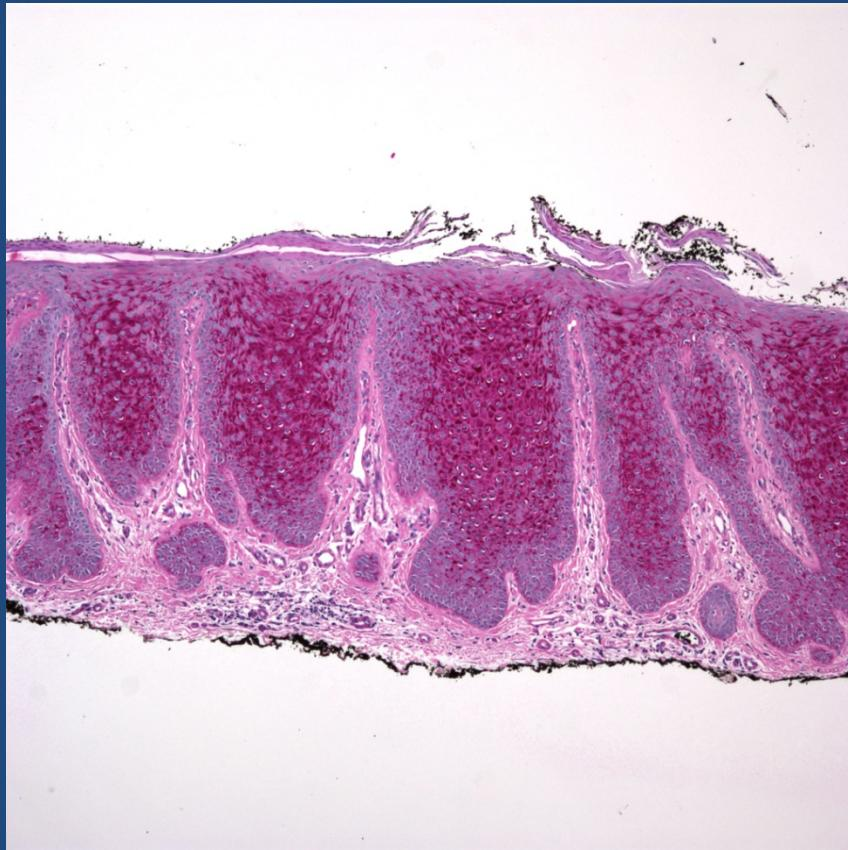

- Sharply circumscribed proliferation of pale to clear staining keratinocytes
- Approaches a psoriasiform configuration
- May have intracorneal neutrophils
- No cytologic atypia
- Glycogen confirmed by PAS+ diastase sensitive