# What is the best diagnosis?

- A. Invasive squamous cell carcinoma
- B. Basal Cell Carcinoma
- C. Hypertrophic lupus erythematosus
- D. Endophytic verruca vulgaris
- E. Chondrodermatitis nodularis helioides

# Chondrodermatitis nodularis helicis

# Pearls



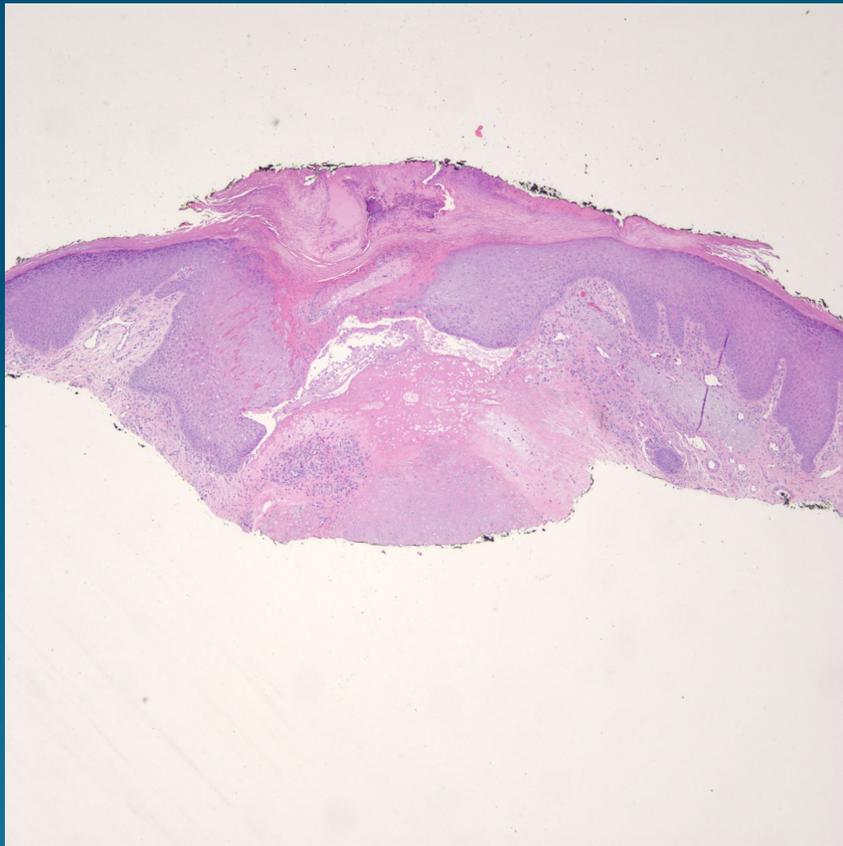

- Variable epidermal hyperplasia overlying cartilage with eosinophilic degenerative changes
- May show ulceration
- Must see cartilage for unequivocal diagnosis
- DDX: Relapsing polychondritis