Superumerary Nipple (Accessory Nipple)

Pearls



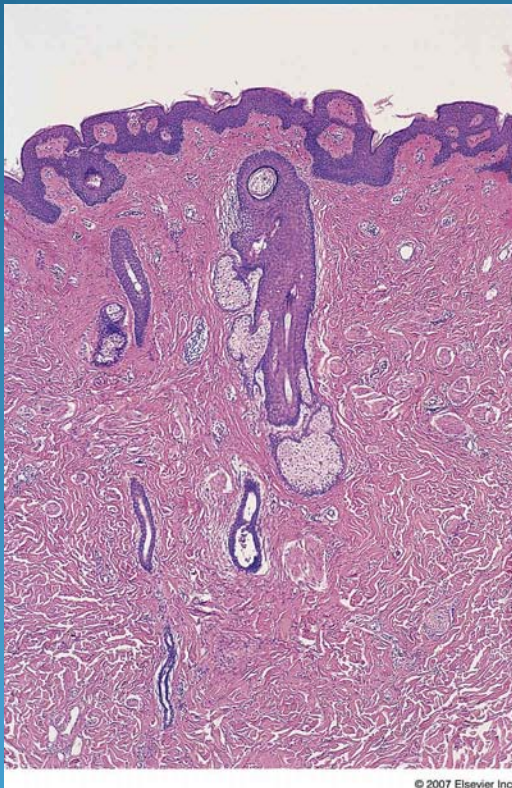

- Invaginated pilosebaceous unit
- Dark staining eccrine ducts
- Smooth muscle
- Trichrome stain may be used to accentuate smooth muscle (red)